

International Journal of Drug Development & Research | July-September 2011 | Vol. 3 | Issue 3 | ISSN 0975-9344 | Available online http://www.ijddr.in Covered in Official Product of Elsevier, The Netherlands ©2010 IJDDR

Protective effect of Solanum torvum on Doxorubicin- induced hepatotoxicity in rats

Mahalaxmi Mohan^{1,2}*, Sarika Kamble¹, J.Satyanarayana², M.Nageshwar², Niranjan Reddy² ¹Department of Pharmacology, M. G. V's Pharmacy College, Panchavati, Nashik, Maharashtra 422 003, India

2*Priyadarshini College of Pharmaceutical sciences, Nampally, Chowdaryguda, Ghatkesar, Ranga Reddy District, Hyderabad- 500 088

Abstract

Hepatotoxicity is one of the main side effects associated with Doxorubicin (DOX) treatment. The aim of the present study was to examine the protective effect of S. torvum in Doxorubicin (DOX) induced hepatotoxicity. Wistar rats received either DOX (67.75 mg/kg, i.v, 2 days before sacrifice) or Solanum torvum (100 mg/kg and 300 mg/kg, p.o.) prior to DOX or S. torvum (100 mg/kg and 300 mg/kg, p.o.) extract alone for 4 weeks. Hepatotoxicity was assessed in rats by recording changes in biochemical and histopathological approaches. Abnormal levels of transaminases (ALT and AST) in blood and the antioxidant defence enzymes superoxide dismutase (SOD) and catalase (CAT) for liver were measured at the end of the treatment schedule. Treatment with S. torvum (100 mg/kg and 300 mg/kg) significantly (p<0.05) decreased the levels of ALT, AST, and increased the anti-oxidant defence enzyme levels of SOD and CAT. Histopathological changes showed that DOX caused significant structural damages to liver like inflammation, congestion and necrosis which was reversed with S. torvum. The results suggest that S. torvum has the potential in preventing the organ toxicity induced by Doxorubicin.

*Corresponding author, Mailing address: **Mahalaxmi Mohan** E-mail: mm_nasik@yahoo.co.in

Key words:

S. torvum, marker enzymes, antioxidant defence enzyme, doxorubicin

How to Cite this Paper:

Mahalaxmi Mohan*, Sarika Kamble, J.Satyanarayana, M. Nageshwar, Niranjan Reddy "Protective effect of *Solanum torvum* on Doxorubicin- induced hepatotoxicity in rats", Int. J. Drug Dev. & Res., July-Sept 2011, 3(3): 131-138

Copyright © **2010 IJDDR, Mahalaxmi Mohan et al.** This is an open access paper distributed under the copyright agreement with Serials Publication, which permits unrestricted use, distribution, and reproduction in any medium, provided the original work is properly cited.

Article History:-----Date of Submission: 18-04-2011 Date of Acceptance: 25-07-2011 Conflict of Interest: NIL Source of Support: NONE

Introduction

Doxorubicin is an anthracycline glycoside antibiotic that possesses a potent and broad spectrum antitumour activity against a variety of human solid tumours and haematological malignancies [1,2].The DOX antitumour effects include mechanisms related

Int. J. Drug Dev. & Res., July-Sept 2011, 3 (3): 131-138 Covered in Scopus & Embase, Elsevier **Covered in Index Copernicus with IC Value 4.68 FULL Length Research Paper** for 2010

to alterations of DNA and the production of free radicals [3]. However its use in chemotherapy has been limited largely due to its diverse toxicities, including cardiac, hepatic, hematological and testicular toxicity [4, 5]. Several studies have shown that the combination of the inflammatory process, free radical oxidative stress, and lipid peroxidation is frequently associated with liver damage, induced by toxic agents such as DOX [6]. Persistent and irreversible liver damage has been as a side effect of DOX therapy. It has been observed that there is an increase in the apoptotic processes in liver tissue after a single dose of DOX [7,8]. It was confirmed that the therapeutic dose of DOX enhanced lipid peroxidation in microsomes and mitochondria in the liver, especially in the presence of Fe^{3+} ions [9]. DOX mediated hepatotoxicity includes focal damage in hepatocytes, vascular damage and steatosis [10].

Solanum torvum Sw. (Solanaceae), commonly known as Turkey berry is an erect spiny shrub of about 4 m tall, evergreen and widely branched. It is native and found cultivated in Africa and West Indies [11]. The fruits and leaves are widely used in Camerooninan folk medicine. The plant is cultivated in the tropics for its sharp tasting immature fruits. It is used in the treatment of stomach pain and skin infections [12]. It possesses antimicrobial [13, 14] antiviral [15], imuno-secretory [16], antiulcer [17], antioxidant [18], analgesic and anti-inflammatory [19], cardiovascular and anti-platelet aggregation activities [20]. Solanum torvum contains a number of potentially pharmacologically active chemicals like isoflavonoid sulfate and steroidal glycosides [21], chlorogenone and neochlorogenone [22] triacontane derivatives [23, 24],22-β-O-spirostanol oligoglycosides [25], 26-O- β -glucosidase [26]. The free radical scavenging effects of the Solanum torvum on DPPH (2, 2-diphenyl-1-picrylhydrazyl) was measured in-vitro. The antioxidant properties of flavonoids and their ability to chelate free iron could be effective in reducing hepatotoxicity of DOX [27].

In view of this, since DOX induced hepatotoxicity is linked to oxidative stress, we have investigated the possible hepatoprotective effect of *Solanum torvum*, against DOX in Wistar rats.

Materials and methods Extract preparation

Dried fruits of Solanum torvum Sw. (Solanaceae) were purchased locally and authenticated by Dr. S. C. Pal, NDMVP Samaj's College of Pharmacy, Nashik, India. The voucher specimen (1731) has been deposited at Agharkar Research Institute, Pune, India. Mature fruits were collected, sundried and grounded. The powder obtained (1kg) was defatted using pet ether (60-80°C). The marc was macerated in ethanol for 3-4 days at room temperature. The filterate was air dried and concentrated under reduced pressure to obtain 120 g, corresponding to a yield of 12.0 % w/w. The total flavanoid content of ethanolic extract of S.torvum was found to be 85.26 ± 0.02 µg rutin equivalent/ mg of extract [28]. The total phenolic content of ethanolic extract of S.torvum was found to be 99.52± 0.42 µg gallic acid equivalent/ mg of extract [29].Appropriate concentrations of the extracts was made in distilled water. The phytoconstituents present in the crude extract are flavonoids, alkaloids, tannins and saponins [30].

Animals

Laboratory breed Wistar albino rats of either sex weighing between 150-200 g, maintained under standard laboratory conditions of $25 \pm 1^{\circ}$ C, and photo period (12 hr dark/12 hr light) were used for the experiment. Commercial pellet diet (Amrut laboratory rat and mice feed, Sangli, India.) and water were provided *ad libitum*. The experiments were carried out according to the guidelines of the Committee for the Purpose of Control and Supervision of Experiments on Animals (CPCSEA),

for 2010

New Delhi, India, and approved by the Institutional Animal Ethical Committee.

Chemicals

Doxorubicin (Oncodria, Sun Pharmaceutical Ind. Ltd. Gujarat, India) was obtained from the local market. 1, 1-diphenyl, 2- picrylhydrazyl (DPPH) were purchased from Sigma-Aldrich, Mumbai. All chemicals for sensitive biochemical assays were obtained from Sigma Chemicals Co. India and Hi media Chemicals, Mumbai, India. Distilled water was used for biochemical assays. ALT and AST kits were obtained from Span Diagnostics Ltd., Surat, India.

Experimental protocol

The animals were randomly divided into the following experimental groups with 5 animals in each group.

Group 1: Vehicle treated group.

Group 2: DOX (67.75 mg/kg, i.v) 2 days before the sacrifice of the animal.

Group 3: *Solanum torvum* (100 mg/kg, p.o.) daily for four weeks.

Group 4: *Solanum torvum* (300 mg/kg, p.o.) daily for four weeks.

Group 5: *Solanum torvum* (100 mg/kg, p.o.) daily for four weeks+ DOX (67.75 mg/kg, i.v, 2 days before sacrifice).

Group 6: *Solanum torvum* (300 mg/kg, p.o.) daily for four weeks + DOX (67.75 mg/kg, i.v, 2 days before sacrifice).

At the end of the treatment schedule, the animals were sacrificed by a high dose of diethyl ether. Blood was withdrawn immediately for enzyme assays and the upper liver lobe was rapidly excised for microscopic examination and biochemical analysis. The hepatic tissue and blood was stored at -20 °C until biochemical analysis [31].

Preparation of Serum and tissue homogenate

Blood was collected and allowed to clot. Serum was separated using R-24 research centrifuge (Remi instruments Ltd., Mumbai) at 5000 rpm for 4 min and used for estimation of ALT and AST. The liver tissue was washed with ice-cold 0.9% saline and homogenized quickly with ice cold 0.1 M Tris HCl buffer (pH 7.5) using Remi homogenizer to give a 10% homogenate. The homogenate was centrifuged at 10,000 rpm for 20 min and the supernatants were used for estimation of SOD and CAT.

Antioxidant Parameters

Superoxide dismutase activity (SOD)

The assay of SOD was based on the ability of SOD to inhibit spontaneous oxidation of adrenaline to adrenochrome [32]. 0.05 ml supernatant was added to 2.0 ml of carbonate buffer and 0.5 ml of 0.01mM EDTA solution. The reaction was initiated by addition of 0.5ml of epinephrine and the autooxidation of adrenaline (3x10⁻⁴ M) to adrenochrome at pH 10.2 was measured by following change in OD at 480 nm. The change in optical density every minute was measured at 480 nm against reagent blank. The results are expressed as units of SOD activity (mg/wet tissue). One unit of SOD activity induced approximately 50% inhibition of adrenaline.

Catalase activity (CAT)

Catalase(CAT): The reaction mixture consisted of 2 ml phosphate buffer (pH 7.0), 0.95 ml of hydrogen peroxide (0.019M) and 0.05ml of supernatant in a final volume of 3 ml. Absorbance were recorded at 240 nm every 10 sec for 1 min. One unit of CAT was defined as the amount of enzyme required to decompose 1 μ mol of peroxide per min, at 25 °C at pH 7.0. The results were expressed as units of CAT U/g of wet tissue [33].

Liver marker enzymes

Blood samples were collected from each animal and the serum obtained by centrifugation was used for determination of ALT and AST (Span Diagnostics., Surat, India.).

Histopathological examination

The Liver tissue was excised and immediately fixed in 10% buffered formalin at the end of the experiment. The tissue specimen was embedded in paraffin after being dehydrated in alcohol and subsequently cleared with xylene. Five-micrometer thick serial histological sections were obtained from the paraffin blocks and stained with hematoxylin and eosin. The sections were examined under light microscope to evaluate pathological changes and photomicrographs were taken.

Statistical analysis

All data were expressed as the mean \pm SEM. For statistical analysis of the data, group means were compared by one-way analysis of variance (ANOVA) followed by Dunnett's test, P<0.05 was considered significant.

Results

Liver marker enzymes

Animals treated with DOX (67.75 mg/kg, i.v, 2 days before sacrifice) significantly increased the levels of liver enzymes i.e. ALT and AST levels. Animals treated with *S. torvum* extract (100 mg/kg and 300 mg/kg) alone have not shown any significant change as compared to control group. Pretreatment with *S. torvum* extract (100 mg/kg and 300 mg/kg) significantly (p<0.05) decreased the levels of ALT and AST in DOX treated animals as compared to DOX group (Table 1).

Antioxidant enzymes

Animals treated with DOX (67.75 mg/kg, i.v, 2 days before sacrifice) significantly (p<0.05) decreased the levels of SOD and CAT. Animals treated with *S. torvum* extract (100 mg/kg and 300 mg/kg) alone have not shown any significant change as compared

to control group. Pretreatment with *S. torvum* extract (100 mg/kg and 300 mg/kg) significantly (p<0.05) increased the levels of SOD and CAT in DOX treated animals as compared to DOX group (Table 2).

Histopathology

In histopathological examination, normal architecture was observed in control animals whereas leukocytic inflammation, centrilobular necrosis, apoptosis, congestion and fatty changes were observed in the liver of DOX treated rats (Fig 1). The lesions were reduced significantly in animals which received *Solanum torvum* (100 mg/kg and 300 mg/kg) prior to DOX.

Discussion

Results of the present study indicate that the ethanolic extract of *S.torvum* significantly protected DOX –induced hepatotoxicity. The dose of DOX used in this study corresponds to the dose that is currently being used in the clinical practice [34]. The overall incidence of cardiotoxicity is about 3% at a total dose of 400 mg/m² in human subjects [35]. In rats the corresponding dose was found to be 67.75 mg/kg using the dose calculator results. Our pilot study data indicated that the dose of DOX used in this study was effective to induce hepatotoxicity in rats.

DOX in the form of DOX semiquinone has been suggested to play a major role in its hepatotoxic action [36]. Semiquinones are unstable under aerobic conditions thereby generating superoxide anion radicals by reacting with molecular oxygen [37]. Hepatocytes are the likely targets of reactive oxygen species attack in the failing liver. It is conceivable that free radicals cause damage at their formation. Consequently, a major source of ROS production, mitochondria could also be major target susceptible to ROS attack [38].

Serum transaminases have long been considered as sensitive indicator of hepatic injury [39]. Injury to

Mahalaxmi Mohan *et al:* Protective effect of *Solanum torvum* on Doxorubicin- induced hepatotoxicity in rats

the hepatocytes alters their transport function and membrane permeability, leading to leakage of enzymes from the cells [40], this leakage causes a decrease in the levels of ALT and AST in hepatic cells but increase in levels of ALT and AST in serum [41]. Administration of DOX to rats significantly increased serum ALT and AST levels. ALT is a more liver specific enzyme. Increase in AST activity is also roughly proportional to the extent of cardiac damage. Our results are in good agreement with those previously reported [42, 43, 44, 45]. However treatment with S. torvum extracts (100 and 300 mg/kg) has resulted in significant (p<0.05) decrease of enzyme activities in DOX treated animals thus considerable offering protection against hepatotoxicity (Table 2).

The nephroprotective mechanism also appears to be through modulation of various anti-oxidant parameters thereby improving the overall antioxidant defence of the renal tissue. Free radical scavenging enzymes such as catalase, superoxide dismustase are the first line cellular defense enzymes against oxidative injury, decomposing O₂ and H₂O₂ before their interaction to form the more reactive hydroxyl radical (OH \cdot). The equilibrium between these enzymes is an important process for the effective removal of oxygen stress in intracellular organelles [46]. In our study, a decrease in concentration of SOD and CAT levels in DOX treated group was observed. S. torvum extract (100 mg/kg and 300 mg/kg) treatment significantly reversed the changes in antioxidant levels induced by DOX treatment. A decrease in the activity of SOD can result in the decreased removal of superoxide ion, which can be harmful to the hepatic cells. Moreover the enhanced SOD activity in the S. torvum treated group might be involved in the scavenging of O-2 generated from DOX. There is a general agreement that flavonoids act as scavengers of reactive oxygen species [47]. The antioxidant properties of Solanum torvum could be attributed to the presence of flavonoid phytoconstituent in it. Moreover, the histopathology data has revealed that treatment with *S.torvum* has protected the renal tissues from necrosis induced by DOX.

Thus, this study revealed that pretreatment with *Solanum torvum* protected hepatic tissues against DOX induced hepatotoxicity.

Conflict of interest

The authors express no potential conflict of interest.

Acknowledgements

The authors acknowledge the technical assistance provided by Mr. Pradeep for histopath study and Dr. Meena Kulkarni, HOD, Dept of histopathology, KBH Dental College, Nashik.

Table 1: Effect of Solanum torvum (100 mg/kg and300 mg/kg) on liver function test in rats treated withDOX

Sr no	Treatment group (mg/kg)	ALT (U/ml)	AST (U/ml)
1	Control	14.00±3.06	7.00 ± 2.31
2	DXR (67.75)	116.0±8.33*	100.7±8.11*
3	ST (100)	20.67±1.76	6.00±1.16
4	ST (300)	20.67±2.67	6.67±0.67
5	ST (100)+DXR (67.75)	28.00±1#	15.67±1.67#
6	ST (300)+DXR (67.75s)	41.33±5.21#	18±0.58#
	F	75.29	108.67

N=5. The observations are Mean \pm SEM. * is p<0.005 as compared to control and # is p<0.005 as compared to DXR (ANOVA followed by Dunnett's test).

ST = Alcoholic extract of *Solanum torvum* DXR= Doxorubicin.

Table 2. Effect of *Solanum torvum* on uperoxide dismutase enzyme (SOD) and catalase (CAT) enzyme of liver tissue in rats treated with DOX

Sr no	Treatment group (mg/kg)	SOD-Liver	Catalase- Liver
1	Control	150.9±6	0.2746±0.0076
2	DXR (67.75)	$35.9 \pm 3.73^*$	$0.01392 \pm 0.0044^{*}$
3	ST (100)	122.84±4.66	0.2752 ± 0.0085
4	ST (300)	142.2 ± 10.2	0.3281 ± 0.0031
5	ST (100)+DXR (67.75)	85.28±10.03#	0.1602±0.0093#
6	ST (300)+DXR (67.75)	181.3±10.5#	0.2664±0.0045#
	F	41.89	297.66

N=5. The observations are Mean \pm SEM. * is p<0.005 as compared to control and # is p<0.005 as compared to DXR (ANOVA followed by Dunnett's test).

ST = Alcoholic extract of *Solanum torvum* DXR= Doxorubicin.

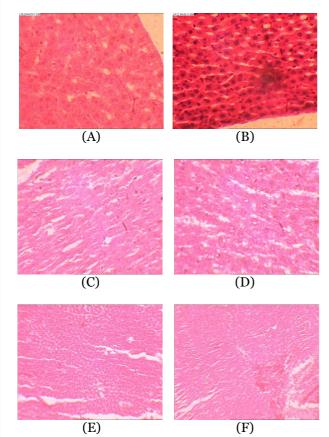

Figure 1- Photomicrographs of histopathological examination (10X) of the liver of Control, ST treated and DOX treated experimental animals

Section of liver from Group A (Control) showing normal architecture. Section of the liver from Group

B (DOX (67.75 mg/kg) rats reveals leukocytic inflammation, centrilobular necrosis, apoptosis, congestion and fatty changes Section of liver from Group C (ST extract-100 mg/kg) and Group D (ST extract-300 mg/kg, p.o.) rats showing normal architecture. Section of the liver from Group E (ST extract -100 mg/kg + DOX-67.75 mg/kg) and Group F(ST extract -300 mg/kg + DOX-67.75 mg/kg) rats shows few inflammatory cells and mild congestion.

References

- [1] Blum RH, Carter SK. (1974) A new drug with significant clinical activity. Ann. Intern. Med. 80, 249-256.
- [2] Calabresi P, Chabner BA. (1990) Chemotherapy of neoplastic diseases, In: Gilman, A.G., Rall, T.W., Nies, A.S., Taylor, P. (eds.), *The Pharmacological Basis of Therapeutics*. NY: Pergamon Press Inc pp. 1203-1263.
- [03] Quiles JL, Huertas JR, Battino M, Mataix J, Ramirez-Tortosa MC. (2002)Antioxidant nutrients and adriamycin toxicity. *Toxicology*.180, 79-95.
- 4) [04] Gillick J, Giles S, Bannigan J, Puri P. (2002)
 Cell death in the early adriamycin rat model . *Pediatr. Surg. Int.* 18, 576-580.
- 5) [05] Yilmaz S, Atessahin A, Sahna E, Karahan I, Ozer S. (2006) Protective effect of lycopene on adriamycin- induced nephrotoxicity and nephrotoxicity. *Toxicology*. 218, 164-171.
- 6) [06] Yagmurca M, Bas O, Mollaoglu H, Sahin O, Nacar A, Karaman O, et al. (2007) Protective effects of erdosteine on doxorubicin-induced hepatotoxicity in rats. *Arch Med Res.* **38**, 380-385.
- [07] Pedrycz A, Wieczorski M, Czerny K. (2004) Increased apoptosis in the rat liver after a single dose of adriamycin administration. *Annales UMCS Sect D.* 59, 313- 318.
- [08] Pedrycz A, Boratynski Z, Wieczorski M, Visconti J. (2005) Ultrastuctural and immunohistochemical evaluation of apoptosis in fetal rat liver after adriamycin administration. *Bull Vet Inst Pulawy*. 49, 475- 479.
- 9) [09] Griffin Green EA, Zaleska MM, Erecsinska M.(1988) Adriamycin induced lipid peroxidation in

mitochondria and microsomes.*Biochem. Pharmacol.* **37**, 3071-3077.

- 10) [10] Pedrycz A, Wieczorski M, Czerny K. (2004) The influence of a single dose of adriamycin on the pregnant rat female liver- histological and histochemical evaluation. Ann Univ Mariae Curie Sklodowska. 59, 319-323.
- 11) [11]. Adjanohoun JE, Aboubakar N, Dramane K, Ebot ME, Ekpere JA, Enoworock EG, Foncho D, Gbile ZO, Kamanyi A, Kamoukom J, Keeta A, Mbenkum T, Mbi CM, Mbielle AL, Mbome IL, Mubiru NK, Naney WL, Nkongmeneck B, Satabie B, Sofowa A, Tanze V, Wirmum CK. (1996) Traditional medicine and pharmacopeiacontribution to ethnobotanical and floristic studies in Cameroon. In: *CNPMS. Porto-Novo*, Benin, pp. 50-52.
- 12) [12] Siemonsma JS, Piluek K. (1994) Plant resources of South-East Asia 8 (PROSEA).Indonesia: Bogor.
- [13] Ajaiyeoba EO. (1999). Comparative phytochemical and antimicrobial studies of Solanum macrocarpum and Solanum torvum leaves. *Fitoterapia*. **70**, 184-186.
- 14) [14] Chah KF, Muko KN, Oboegbulem SI (2000) Antimicrobial activity of methanolic extract of Solanum torvum fruit. *Fitoterapia*. 71, 187-189.
- 15) [15] Arthan D, Svasti J, Kittakoop P, Pittayakhachonwut D, Tanticharoen M, Thebtaranonth Y. (2002) Antiviral isoflavonoid sulfate and steroidal glycosides from the fruits of Solanum torvum. *Phytochemistry*. **59**, 459-463.
- 16) [16] Israf DA, Lajis NH, Somchit MN, Sulaiman MR. (2004) Enhancement of ovalbumin-specific IgA responses via oral boosting with antigen coadministered with an aqueous Solanum torvum extract. *Life Sci.***75**, 397-406.
- 17) [17] Nguelefack TB, Feumebo CB, Watcho GAP, Tatsimo S, Atsamo AD, Tane P, Kamanyi A, et al. (2008) Anti- ulcerogenic properties of the aqueous and methanol extracts from the leaves of Solanum torvum Swartz (Solanaceae) in rats. *J. Ethnopharmacol.* 119 (1), 135-140.
- [18] Sivapriya M, Srinivas L. (2007) Isolation and purification of a novel antioxidant from the water

extract of Sundakai (Solanum torvum) seeds. *Food Chemistry*. **104**, 510-517.

- 19) [19] Ndebia EJ, Kamga R, Nchunga-Anye NB.
 (2007) Analgesic and anti-inflammatory properties of aqueous extract from leaves of Solanum torvum (Solanaceae). *AJTCAM*. **4**, 240-244.
- 20) [20] Nguelefack TB, Mekhfi H, Dimo T, Afkir S, Nguelefack-Mbuyo EP, Legssyer A, Ziyyat A. (2008) Cardiovascular and anti-platelet aggregation activities of extracts from Solanum torvum (Solanaceae) fruits in rat. J.Com. Int. Med. 5 (1), 1-11.
- [21] Yahara S, Yamashita T, Nozawa N, Nohara T.
 (1996) Steroidal glycosides from *Solanum torvum*. *Phytochemistry*. 43, 1069-1074.
- 22) [22] Carabot CA, Blunden G, Patel VA. (1991) Chlorogenone and neochlorogenone from the Unripe fruits of Solanum torvum. *Phytochemistry*. **30**, 1339-1341.
- [23] Mahmood U, Shukla YN, Thakur RS. (1983) Non-alkaloidal constituents from Solanum torvum leaves. *Phytochemistry*. 22, 167-170.
- [24] Mahmood U, Agrawal PK, Thakur RS. (1985) Torvonin-A, a spirostane Saponin from Solanum torvum leaves. *Phytochemistry*. 24, 2456-2457.
- 25) [25] Iida Y, Yanai Y, Ono M, Ikeda T, Nohara T.
 (2005) Three unusual 22-β- O-23-hydroxy-(5α)-spirostanol glycosides from the fruits of Solanum torvum. *Chemical & Pharmaceutical Bulletin.* 53, 1122-1125.
- 26) [26] Arthan D, Kittakoop P, Esen A, Svasti J. (2006) Furostanol glycoside 26- O-β glucosidase from the leaves of Solanum torvum. *Phytochemistry*. 67, 27-33.
- 27) [27] Vaclavıkova R, Kondrova E, Ehrlichova DM, Boumendjel A, Kovar J, Stopka P, et al. (2008) The effect of flavonoid derivatives on doxorubicin transport and metabolism. *Bioorg. Med. Chem.* 16, 2034-2042.
- 28) [28] Woisky R, Salatino A. (1998) Analysis of Propolis: some parameters and Procedures for chemical quality control. *J. Agri.Res.* **37**, 99-105.
- 29) [29] Slinkard K, Singleton VL. (1977) Total Phenol analyses: Automation and comparison with manual methods. *Am. J. Enol. Vitic.* **8**, 49-55.

Mahalaxmi Mohan *et al:* Protective effect of *Solanum torvum* on Doxorubicin- induced hepatotoxicity in rats

- [30] Kokate CK. (1994) In: Practical Pharmacognosy, 3rd Edn., Vallabh Prakashan, New Delhi, p.107-109.
- [31] Galisteoa M, Sua´ rezb A, Montillaa MP, M. Fernandezc MI, Gilb A, Navarroa MC. (2006).
 Protective effects of Rosmarinus tomentosus ethanol extract on thioacetamide-induced liver cirrhosis in rats.*Phytomedicine*. 13,101–108.
- 32) [32] Saggu H, Cooksey J, Dexter DA. (1989) Selective increase in particulate Superoxide dismutase activity in Parkinsonian subtansia nigra. *J. Neurochem.* 53, 692-697.
- 33) [33] Beers JR, and Sizer IW. (1952) A spectrophotometric method for measuring the breakdown of hydrogen peroxide by catalase. J Biol Chem. 115,133-140.
- [34] Chabner BA, Ryan DP, Paz-Ares L, Garcia-Carbonevo R, Calabresi P. (2001) Antineoplastic agents. In: Hardman, J.G., Limbird, L.E., Gilman, A.G. (Eds.), *Goodman and Gilman's the Parmacological Basis of Therapeutics*. McGraw-Hill Companies Inc., USA, pp. 1389-1459.
- 35) [35] Tallaj JA, Veronica F, Rayburn BK, Pinderski L, Benza RL, Pamboukian S, Foley B, Bourge RC.
 (2005) Response of Doxorubicin-induced cardiomyopathy to the current management stratergy of heart failure. J. Heart Lung Transplant. 24, 2196-2200.
- 36) [36] Bachur NR, Gordon SL, Gee MV, Kon H. (1979) NADPH-cytochrome P450 reductase activation of quinone anticancer agents to free radicals. *Proceedings of the National Academy of Sciences USA*. **76**, 954-957.
- [37] Lee V, Randhawa AK, Singhal PK. (1991) Adriamycin induced myocardial dysfunction in vitro is mediated by free radicals. *Am. J. Physiol.* 261, H989-H995.
- 38) [38] Kalender Y, Yel M, Kalender S. (2005) Doxorubicin hepatotoxicity and hepatic free radical metabolism in rats. The effects of vitamin E and catechin. *Toxicology*.209, 39-45.
- 39) [39] Molander DW, Wroblewsk F, La Due, JS.
 (1955) Transaminase compared with cholinesterase and alkaline phosphatase an index of hepatocellular integrity. *Clin. Res. Proc.* **3**, 20-24.

- 40) [40] Ziemmerman HJ, Seef LB. (1970) Enzymes in hepatic disease. In: Goodley, E.L. (Ed), *Diagnostic Enzymology*. Lea and Febiger, Philadelphia, pp.1-38.
- [41] Yadav NP, Dixit VK. (2003) Hepatoprotective activity of leaves of Kalanchoe pinnata. Pers. J Ethnopharmacol. 86, 197-202.
- 42) [42] Injac R, Perse M, Boskovic M, Djordjevic-Milic V, Djordjevic A, Hvala A, et al.(2008). Cardioprotective effects of fullerenol C60(OH)24 on a single dose doxorubicin induced cardiotoxicity in rats with malignant neoplasm. *Technol Cancer Res Treat.* 7, 15–26.
- 43) [43] Al-Habri MM, Al-Gharably NM, Al-Shabanah OA, Al-Bekairi AM, Osman AM, Tawfik HN. (1992) Prevention of doxorubicin-induced myocardial and haematological toxicities in rats by the iron chelator desferrioxamine. *Cancer Chemother Pharmacol.* 31, 200-204.
- 44) [44] Al-Nasser IA. (1998) In vivo prevention of adriamycin cardiotoxicity by cyclosporin A or FK506. *Toxicology*. 131, 175-181.
- [45] Venkatesan N. (1998) Curcumin attenuation of acute adriamycin myocardial toxicity in rats. *Br. J. Pharmacol.* 124, 425-427.
- [46] Singal PK, Li T, Kumar D, Danelisen I, Hiskovic N. (2000) Adriamycin-induced heart failure: mechanism and modulation. *Mol. Cell. Biochem.* 207, 77-86.
- 47) [47] Haenen GRMM, Janssen FP, Bast A. (1993) The antioxidant properties of five (O-β hydroxyethyl) rutosides of the flavonoid mixture Venoruton. *Phlebol Suppl.* **1**, 10-17.

